

Radiology MRI

ARRT Magnetic Resonance Imaging (MRI)

Questions And Answers PDF Format:

For More Information – Visit link below:

<https://www.certsgrade.com/>

Version = Product



Latest Version: 6.0

Question: 1

What do you offer a patient to make the experience more comfortable?

- A. Gloves.
- B. Coils.
- C. Earplugs.
- D. RF.

Answer: C

Explanation:

To enhance patient comfort during an MRI procedure, several items can be offered that cater to both physical comfort and sensory sensitivities. Here are some of the most commonly provided items:

Gloves: These can be offered to patients who might feel cold in the MRI room, which is often kept at a lower temperature to maintain the equipment's optimal functioning. Gloves help in keeping the patient's hands warm and comfortable during the procedure.

Earplugs: Due to the operational nature of the MRI machine, it generates a significant amount of noise which can be disturbing or even distressing to patients. Offering earplugs is a simple yet effective way of reducing the noise exposure, thereby making the scanning process less intimidating and more comfortable. In facilities where available, headphones might also be provided. These not only serve the same purpose as earplugs by dampening the noise but can also be used to play music or guided meditation tracks, which can further help in calming and distracting the patient during the procedure.

Coils: MRI coils are critical components used during the scanning. They are responsible for receiving the signal that creates the images. While not an item offered for comfort in the traditional sense, ensuring that the coils are correctly positioned and padded can significantly enhance patient comfort. Proper positioning helps in minimizing the need for repositioning and prolonging the procedure, thus making the experience quicker and more comfortable for the patient.

RF (Radiofrequency) Shields: These are used to protect the patient from unnecessary exposure to radiofrequency energy. RF shields are integral to patient safety but also contribute to comfort as they help in maintaining an even temperature around the patient and reduce the sensation of warmth that some patients might feel during the procedure.

Each of these items plays a specific role in improving patient experience during an MRI scan. By addressing both physical comfort and psychological ease, healthcare providers can ensure a smoother and less stressful procedure, potentially enhancing the quality of the diagnostic images through better patient cooperation.

Question: 2

How should you position your legs when lifting?

- A. Apart with knees bent.

- B. Apart with knees straight.
- C. Together with knees bent.
- D. Together with knees straight.

Answer: A

Explanation:

When lifting, it is crucial to position your legs apart with knees bent. This stance is recommended because it helps in maintaining proper body mechanics, which are essential for preventing injuries. By keeping your legs slightly apart, you increase your base of support. This wider base helps in stabilizing your body, making it easier to maintain balance while lifting.

Bending your knees while keeping them apart is equally important because it allows you to use the strength of your legs when lifting, rather than relying on your back. Lifting with your back, particularly with straight legs, puts an enormous strain on your spinal column and the muscles supporting it, which can lead to muscle strains, ligament sprains, and herniated discs. In contrast, bending your knees transfers the effort to your powerful leg muscles, significantly reducing the risk of back injuries.

This position not only protects you from harm but also ensures that you can lift more efficiently and effectively. Engaging your leg muscles allows you to handle heavier loads than you could manage using just your back. Additionally, maintaining proper body mechanics is crucial not only for your safety but also for the safety of the person or object you are lifting. It ensures that the lift is performed smoothly and with control, minimizing the risk of dropping the load or causing harm due to sudden movements. In summary, when preparing to lift something, always remember to stand with your legs apart to form a stable base and keep your knees slightly bent to engage your leg muscles. This practice will keep both you and your load secure, helping to prevent injuries and ensure safe lifting practices.

Question: 3

When imaging a forearm, the patient is usually placed in which of the following positions?

- A. Prone.
- B. On the side opposite the suspected injury.
- C. On the side with the suspected injury.
- D. Supine.

Answer: D

Explanation:

When imaging a forearm, the patient is usually placed in the supine position. This means that the patient is lying on their back, facing upward.

The supine position is preferred because it allows for easy access to the forearm and helps in maintaining the limb in a stable and neutral position. This positioning is crucial for obtaining clear and accurate images. In the supine position, the radiographer can easily adjust the arm and the imaging equipment to best visualize the area of interest, whether it involves the radius, ulna, or the joints. Depending on the specifics of the injury or the details required by the healthcare provider, the arm may be positioned in different ways while the patient remains supine. Commonly, the arm is either placed alongside the body or extended above the head in what is known as the swimmer's position. The

swimmer's position is particularly useful for improving visibility in areas that can be obscured by other anatomical structures when the arm is placed alongside the body.

Additionally, the orientation of the wrist and hand is important. Typically, the wrist and hand should face upwards. This palm-up position is known as supination. It allows for a better alignment of the bones and soft tissues of the forearm, providing optimal imaging results.

It is essential for the radiographer to ensure that the patient is comfortable and the forearm is immobilized during the imaging process to prevent movement that could blur the images. Pillows or foam supports may be used to help maintain the correct position and provide comfort.

In conclusion, the supine position is standard for forearm imaging due to its effectiveness in providing clear and detailed images while maintaining patient comfort. Adjustments to the arm's position, such as using the swimmer's position or altering the orientation of the wrist, are made based on the specific requirements of the imaging procedure.

Question: 4

MIP image stands for what in regards to MRI?

- A. Minimum Ideal Projection image.
- B. Maximum Intensity Protected image.
- C. Minimum Intensity Projection image.
- D. Maximum Intensity Projection image.

Answer: D

Explanation:

MIP in the context of MRI stands for "Maximum Intensity Projection." This imaging technique is particularly useful in radiological analysis as it helps in visualizing high-intensity signals within a volumetric dataset. Maximum Intensity Projection works by projecting the voxels with the highest intensity values along a visualized line from a viewpoint through the data to the viewer's eye. This technique is crucial for emphasizing bright structures in a series of images, making it ideal for certain types of diagnostic tests.

In practice, the use of Maximum Intensity Projection is essential in studies like angiography or any imaging scenario where high contrast is needed to delineate structures from their surroundings. For instance, in a brain MRI, MIP can be invaluable for highlighting blood vessels against the background of brain tissue. By focusing on the brightest points, MIP images can clearly show the pathway of these vessels, aiding in the diagnosis and assessment of conditions such as aneurysms or vascular malformations.

Another advantage of MIP is its ability to provide images that represent a thicker slice compared to standard axial, coronal, or sagittal MRI scans. This can be particularly useful when a more comprehensive view of an area is required, without the need to manually review multiple thin slices. Radiologists can assess a larger volume of tissue in a single image, facilitating quicker and potentially more accurate diagnoses.

However, while MIP images provide valuable insights, they also have limitations. Since they only display the maximum intensity values, other potentially important information in the image may be obscured. For example, lower intensity structures behind a high-intensity area may not be visible in a MIP image. This is why MIP is often used in conjunction with other imaging types to provide a more complete overview of the examined area.

Ultimately, the use of Maximum Intensity Projection in MRI represents a crucial tool in the radiologist's arsenal, allowing for enhanced visualization of high-intensity structures within a complex tissue environment. This capability ensures that radiologists can more effectively diagnose and treat various medical conditions, enhancing patient care outcomes.

Question: 5

An imaging technique in which a radiopaque substance is either swallowed or injected, and x-rays are then taken to outline the area of the body containing the radiopaque substance is known as which of the following?

- A. Computed tomography scan.
- B. Contrast study.
- C. Magnetic resonance imaging.
- D. Doppler ultrasonography.

Answer: B

Explanation:

The correct answer to the question is a "Contrast study." This imaging technique involves the use of a radiopaque substance — a type of contrast agent that blocks X-rays and appears white on X-ray images — to enhance the visibility of internal structures in radiographic procedures. This substance can either be swallowed or injected into the body, depending on the area to be examined.

In a contrast study, when the radiopaque substance is administered, it travels through the body and reaches the specific area that needs to be examined. As X-rays pass through the body, they are absorbed differently by various tissues and by the radiopaque substance. The contrast agent thus creates a clear demarcation of organs or vessels on the X-ray film or digital media, appearing prominently due to its high density, which effectively blocks the X-rays.

This technique is particularly useful for visualizing and assessing conditions that affect the gastrointestinal tract, blood vessels, urinary system, and other areas. For instance, in a barium swallow test, a patient swallows a barium-containing liquid that coats the lining of the esophagus, stomach, and small intestine. X-rays are then taken to track the barium's movement through the digestive tract, revealing details about the anatomy and function of these organs that might not be visible on standard X-rays.

Similarly, in an angiogram, a contrast agent is injected into the bloodstream to visualize the blood vessels. The radiopaque substance helps in identifying blockages, aneurysms, or other abnormalities of the blood vessels. This method enhances the diagnostic capabilities of X-rays and helps healthcare providers in making accurate assessments and treatment plans based on the detailed imagery provided by the contrast study.

Thus, contrast studies are invaluable in the field of medical imaging, providing critical information that aids in the diagnosis and management of various medical conditions.

Question: 6

Artifacts that result from the movement of blood and other fluids are known as which of the following?

- A. Motion artifacts.
- B. Fluid artifacts.
- C. Flow artifacts.
- D. Pulse artifacts.

Answer: C

Explanation:

The correct answer to the question "Artifacts that result from the movement of blood and other fluids are known as which of the following?" is "Flow artifacts."

Flow artifacts are commonly encountered in medical imaging techniques, particularly in MRI (Magnetic Resonance Imaging). They occur due to the movement of fluids within the body, such as blood, cerebrospinal fluid, or other liquid substances that flow during the imaging process. These movements can distort the image by creating areas that appear incorrectly either too bright or too dark.

In the context of MRI, the movement of blood or other fluids can affect the magnetic fields and the radiofrequency pulses used to create images. This results in the generation of false signals or the loss of signal in certain areas of the image. For instance, flowing blood might appear as a signal void or as an unusually bright area depending on the imaging technique and parameters used.

To mitigate these flow artifacts, several techniques can be applied. Presaturation pulses are one such technique. They work by applying an additional magnetic field to saturate the spins in moving fluids before they enter the imaging slice. This saturation prevents the moving fluid from contributing to the signal in the image, thereby reducing the artifact.

Another method to reduce flow artifacts is the use of spin echo sequences. Spin echo sequences help in refocusing the spins and thus can effectively null the signals from moving blood. This happens because the moving blood leaves the imaging plane before the echo is formed, resulting in a reduction of its signal on the final image.

Understanding and managing these artifacts are crucial for improving the accuracy and quality of MRI images. By effectively employing techniques like presaturation pulses and spin echo sequences, radiologists and technicians can enhance the diagnostic utility of MRI by minimizing potential misinterpretations caused by flow artifacts.

Question: 7

Which of the following suppresses cerebral spinal fluid?

- A. EPI.
- B. FLAIR.
- C. GRE.
- D. STIR.

Answer: B

Explanation:

FLAIR, which stands for Fluid Attenuated Inversion Recovery, is a specific type of magnetic resonance imaging (MRI) sequence used in the imaging of the brain and spinal cord. FLAIR is particularly useful in cases where it is important to differentiate between normal and abnormal tissues and is extensively

used in the assessment of various neurological conditions, including multiple sclerosis, stroke, and brain tumors.

The FLAIR sequence is designed to nullify the signal from cerebrospinal fluid (CSF) in order to enhance the contrast of lesions or abnormalities near or involving the CSF spaces. It achieves this through the use of an inversion recovery set to null fluids. In a typical MRI sequence, CSF appears very bright, which can sometimes obscure underlying pathology. By suppressing the CSF signal, FLAIR makes these pathologies more conspicuous.

The technique involves an inversion time that is specifically calibrated to the longitudinal relaxation time (T1) of water at a given magnetic field strength. This inversion time is generally longer than that used in another common MRI sequence, the Short Tau Inversion Recovery (STIR). While STIR is also used for suppressing specific signals (primarily fat signal in the context of musculoskeletal imaging), FLAIR is optimized for water suppression, making it particularly effective for imaging the brain and spinal cord where water is abundant in the form of CSF.

In practical terms, FLAIR imaging is advantageous because it enhances the detection and delineation of lesions such as gliosis, demyelination, and other changes in tissue type that occur next to the ventricles or within the sulci, where CSF is usually present. This makes it invaluable in diagnosing and monitoring diseases like multiple sclerosis, where lesions may be closely associated with CSF spaces. Moreover, FLAIR can improve the visibility of subtle changes in brain tissue, such as those caused by edema or the early stages of an infarct.

In summary, FLAIR is a critical tool in neurological MRI because of its ability to suppress the bright signal of CSF, thereby improving the contrast between normal brain tissue and pathology. This feature allows clinicians to better visualize and evaluate conditions that affect the brain and its surrounding fluid spaces.

Question: 8

The volume of blood that flows into a gram of tissue is known as which of the following?

- A. Perfusion.
- B. Voxelation.
- C. Percussion.
- D. Effusion.

Answer: A

Explanation:

The correct term for the volume of blood that flows into a gram of tissue is "Perfusion." Perfusion refers specifically to the delivery of blood to a capillary bed in the biological tissue. The term is crucial in various medical and scientific contexts, particularly concerning the circulation of blood within an organ or tissue, ensuring that nutrients and oxygen are delivered and waste products are removed.

Perfusion can be measured to assess how well blood is flowing to various parts of the body, especially vital organs like the brain, heart, and kidneys. In medical imaging, notably in Magnetic Resonance Imaging (MRI) techniques, perfusion is used to observe and quantify blood flow in tissues. Changes in perfusion often indicate pathology. For instance, in stroke management, perfusion imaging can help identify areas of the brain that are still viable despite impairment in blood flow.

In the context of diagnostic imaging, areas of high and low perfusion can appear differently, which helps in diagnosing conditions such as ischemic strokes, tumors, and other anomalies. High perfusion areas

might indicate high metabolic activity or inflammation, while low perfusion could suggest necrosis or decreased metabolic activity.

The other terms listed - Voxelation, Percussion, and Effusion - are not related to the concept of blood flow into tissue. Voxelation is a process related to the division of three-dimensional space in digital imaging processes; Percussion is a diagnostic technique used in medicine that involves tapping on a surface to determine the underlying structure; and Effusion pertains to an escape of fluid into a body cavity, such as in pleural effusion (fluid in the lung cavity).

Understanding perfusion is essential not only in diagnostics but also in therapeutic contexts, where interventions may aim to improve or restore perfusion to tissues. For example, in treatments for heart attacks or strokes, restoring perfusion quickly is critical to preserving tissue function and improving outcomes.

Question: 9

What is the approximate maximum strength of a superconducting magnet?

- A. 7 T.
- B. 5 T.
- C. 3 T.
- D. 1 T.

Answer: A

Explanation:

Superconducting magnets are a type of electromagnet made from coils of superconducting wire. They can generate extremely high magnetic fields without the heat and energy loss experienced by typical electromagnets. When cooled below their superconducting transition temperature, these wires lose all electrical resistance, allowing much larger currents to be passed through them, which in turn produces significantly stronger magnetic fields.

The strength of a superconducting magnet, which is the intensity of the magnetic field it can generate, is primarily limited by the type of superconducting material used and its critical temperature and magnetic field. The critical parameters determine how much current the wire can carry and how strong a magnetic field the wire can withstand before it becomes non-superconducting. Common materials used in these magnets include niobium-titanium (NbTi) and niobium-tin (Nb₃Sn), each having different performance characteristics.

The maximum magnetic field strength achievable by modern superconducting magnets can exceed 7 teslas (T), which is considerably higher than the field strength possible with permanent magnets or traditional electromagnets. However, some specialized research magnets have achieved even higher fields. For instance, in laboratory settings, fields over 20 T have been produced by combining high-performance superconductors and innovative magnet designs. The 7 T mentioned as a typical maximum is conservative and applicable to many medical MRI systems and other commercial applications.

In the most advanced configurations, such as those used in magnetic resonance imaging (MRI) and in particle physics experiments (like those conducted at CERN), the superconducting magnets are crucial for their ability to provide sustained, high-intensity magnetic fields which are essential for the operation of these devices. The higher the magnetic field, the better the resolution in MRI scans, and the more effective the bending and focusing of particle beams in accelerators.

Thus, while 7 T is a representative figure for many practical applications, the frontier of superconducting magnet technology continuously extends as materials science and cryogenic technology improve, leading to even higher possible field strengths in the future.

Question: 10

Which type of signal occurs after the RF pulse?

- A. RF.
- B. Slew rate.
- C. FID.
- D. Resistive.

Answer: C

Explanation:

The correct answer to which type of signal occurs after the RF pulse is Free Induction Decay (FID). This phenomenon is crucial in magnetic resonance imaging (MRI) and nuclear magnetic resonance (NMR) spectroscopy. After an RF pulse is applied to a sample within a magnetic field, the nuclei of the atoms in the sample are excited from their equilibrium position.

When the RF pulse is turned off, the excited nuclei do not immediately return to their original state. Instead, they begin to precess around the axis of the magnetic field at their characteristic Larmor frequency. This precession induces a signal in the receiver coil, which is termed as Free Induction Decay (FID). The FID signal represents the decay of the rotating magnetic moments of the nuclei as they relax back to their equilibrium state. The decay occurs because of inhomogeneities in the magnetic field and interactions among the spins.

The FID signal is an exponentially decaying sinusoidal signal and its analysis allows for the determination of the properties of the nuclei and their environment. The frequency components of the FID signal correspond to the chemical environments of the nuclei, while the decay constants are related to molecular dynamics and interactions. Therefore, FID is critical for the determination of molecular structure, dynamics, and composition.

To summarize, Free Induction Decay is the signal detected following the cessation of an RF pulse, characterized by a decay of the nuclear magnetic resonance signal. This decay is a direct result of the natural precession of magnetic moments returning to thermal equilibrium, providing valuable data for analysis in various scientific and medical applications.

For More Information – **Visit link below:**
<https://www.certsgrade.com/>

PRODUCT FEATURES

-   **100% Money Back Guarantee**
-   **90 Days Free updates**
-   **Special Discounts on Bulk Orders**
-   **Guaranteed Success**
-   **50,000 Satisfied Customers**
-   **100% Secure Shopping**
-   **Privacy Policy**
-   **Refund Policy**

16 USD Discount Coupon Code: **NB4XKTMZ**



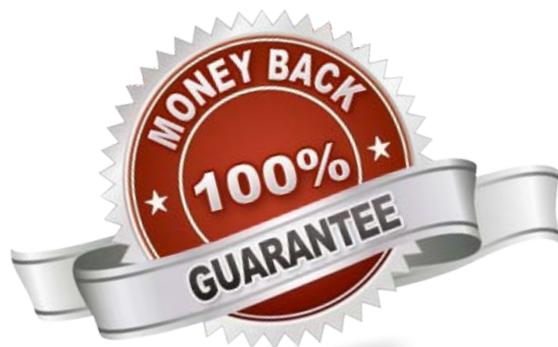

Visit us at: <https://www.certsgrade.com/pdf/mri>